

Management of patients with combined arterial hypertension and aortic valve stenosis : a consensus document from the Council on Hypertension and Council on Valvular Heart Disease of the European Society of Cardiology, the European Association of Cardiovascular Imaging (EACVI), the European Association of Percutaneous Cardiovascular Interventions (EAPCI)

Costantino Mancusi^{1,2}, Giovanni de Simone^{1,2}, Jana Brguljan Hitij³, Isabella Sudano⁴, Felix Mahfoud⁵, Gianfranco Parati⁶, Thomas Kahan⁷, Emanuele Barbato^{1,2}, Luc A. Pierard⁸, Madalina Garbi⁹, Frank A. Flachskampf¹⁰, Eva Gerdtts^{11,12}

1. Hypertension Research Center, Federico II University Hospital, Naples (ITALY)
2. Department of Advanced Biomedical Science, Federico II University of Naples, (ITALY)
3. Hypertension Division, Department of Internal Medicine, University Medical Centre Ljubljana, Medical Faculty Ljubljana, Slovenia
4. University Heart Center Zurich Department of Cardiology, University Hospital and University of Zürich, (Switzerland)
5. Saarland University Hospital, Department for Cardiology, Angiology, Intensive Medicine, Homburg/Saar, Germany
6. Dept of Medicine and Surgery, University of Milano-Bicocca & Istituto Auxologico Italiano, IRCCS, Cardiology Unit, Milan, Italy
7. Karolinska Institutet, Department of Clinical Sciences, Danderyd Hospital, Division of Cardiovascular Medicine, Stockholm, Sweden
8. Department of Cardiology, Heart Valve Clinic, University Hospital Sart-Tilman, Liège, Belgium.
9. Royal Papworth Hospital, Cambridge, UK

© Published on behalf of the European Society of Cardiology. All rights reserved. © The Author 2020.
For permissions, please email: journals.permissions@oup.com

10. Department of Medical Sciences, Uppsala University, and Clinical Physiology and Cardiology, Akademiska, Uppsala, Sweden

11. Department of Clinical Science, University of Bergen, Bergen (NORWAY)

12. Department of Heart Disease, Haukeland University Hospital, Bergen (NORWAY)

Correspondence to:

Prof. Giovanni de Simone,

Hypertension Research Center, Federico II University, Naples, ITALY

Via Pansini 5, bld.2

80131 Naples

Phone: +390817462211; Email: simogi@unina.it.

Word count (manuscript, figure legend): 3890

Word count of abstract: 202

Number of figures: 2

Abstract

Aortic valve stenosis (AS) is the third most common cardiovascular disease. The prevalence of both AS and arterial hypertension increases with age, and the conditions therefore often co-exist. Co-existence of AS and arterial hypertension is associated with higher global left ventricular (LV) pressure overload, more abnormal LV geometry and function, and more adverse cardiovascular outcome. Arterial hypertension may also influence grading of AS, leading to underestimation of the true AS severity. Current guidelines suggest re-assessing patients once arterial hypertension is controlled. Management of arterial hypertension in AS has historically been associated with prudence and concerns, mainly related to potential adverse consequences of drug-induced peripheral vasodilatation combined with reduced stroke volume due to the fixed LV outflow obstruction. Current evidence suggests that patients should be treated with antihypertensive drugs blocking the renin-angiotensin aldosterone system, adding further drug classes when required, to achieve similar target blood pressure values as in hypertensive patients without AS. The introduction of trans-catheter aortic valve implantation has revolutionized the management of patients with AS, but requires proper blood pressure management during and following valve replacement. The purpose of this document is to review the recent evidence and provide practical expert advice on management of hypertension in patients with AS.

KEYWORDS:

Aortic valve stenosis; left ventricular hypertrophy, aortic valve calcification; arterial hypertension; drug therapy, cardiovascular risk, prognosis, aortic valve replacement

Preamble

The following document summarizes and critically evaluates available evidence on the management of hypertensive patients with aortic valve stenosis. The consensus document enrolled experts in the field of hypertension, valvular heart disease, cardiovascular imaging, invasive cardiology, representing different associations and councils of ESC. Due to the lack of robust data coming from randomized control trials and meta-analyses, the indications reported in this Consensus document are the result of discussion and agreement among the experts participating in the task force and do not represent guideline recommendations.

Prevalence of arterial hypertension in patients with aortic stenosis

Aortic valve stenosis (AS) is the most frequent type of valvular heart disease requiring valve replacement (1) (2). *While AS typically is secondary to degeneration of a tricuspid aortic valve in older patients, bicuspid aortic valve is the most common cause of AS in younger patients. In patients with bicuspid aortic valve disease coexistence of AS is among of the main determinant of ascending aorta dilatation* (3) (4). The prevalence of AS increases exponentially with age, being approximately 3% in subjects over the age of 75 (5) (6) and up to 10% in octogenarians (7).

The prevalence of both arterial hypertension and AS increases with age and these two conditions therefore are commonly co-existing. In a study including information from of 3.39 million hospital discharges in Ireland, the probability of arterial hypertension was 4-fold higher in the presence of AS (8). In the Cardiovascular Health Study, aortic valve sclerosis was present in 37% and AS in 2.6% among subjects aged >65 years. A history of arterial hypertension increases relative risk of AS by 23% (9). In a cohort study of 5.4 million subjects without known cardiovascular disease in United Kingdom, long-term exposure to elevated BP across its whole spectrum was associated with increased risk of AS (10). Among older patients with AS, arterial hypertension is a common comorbidity found in up to 78% of patients in population based studies (11) (12). With aging population in many countries, the combination of AS and arterial

hypertension is expected to become even more frequent.

Arterial hypertension, per se, is a risk factor for developing AS and, in small studies, has been associated with progression of stenosis and valve calcification (13) (14), and earlier development of cardinal symptoms (15). However, in the large, prospective Simvastatin Ezetimibe in Aortic Stenosis (SEAS) study, which followed 1873 patients with initially mild-moderate AS for a median of 4.3 years, the disease progression did not differ between normotensive and hypertensive subjects (16).

Blood Pressure Measurements and Aortic Stenosis

Most studies addressing the association between arterial hypertension and calcific AS have reported conventional office blood pressure (BP) only, and clinical practice has entirely been based on such measurements, which should be conducted according to current recommendations (17). However, ambulatory blood pressure monitoring (ABPM) is more accurate than office BP to confirm the diagnosis of sustained arterial hypertension, (i.e. to exclude white-coat hypertension), but also allows assessing severity of arterial hypertension throughout the 24-h period and detecting nocturnal hypo- and hypertension. ABPM can therefore reveal specific BP patterns, such as nocturnal non-dipping, and alterations in short term BP variability (18) (19). Current guidelines advocate wider use of ABPM in the management of arterial hypertension (17). Furthermore, results of a cross sectional observational study suggests awake, asleep, and 24-hour mean diastolic BP values (but not office systolic or diastolic BP) to be independently associated with more advanced aortic valve calcification (13). Based on these data, and on the background of the solid evidence on the advantages of ABPM in the hypertensive population (18), the opinion of the present expert panel is that ABPM should be more widely used also in the management of AS patients with arterial hypertension. However, whether improving BP control by means of ABPM might provide additional clinical benefit as compared to management based only on clinic BP measurements remains to be evaluated.

EXPERT PANEL CONSENSUS, BOX 1

- **Blood pressure should be regularly monitored in patients with aortic valve stenosis (AS).**
 - **Ambulatory blood pressure monitoring may be considered to confirm and refine diagnosis, and optimize management of hypertension in AS.**
-

Impact of hypertension on left ventricular structure and function in AS

Traditionally, left ventricular (LV) remodeling in AS has been considered compensatory to increased wall stress related to the severity of valve obstruction. It is, however, well documented that the presence of arterial hypertension in patients with AS substantially influences LV remodeling and function, in addition to aortic root dimension (20) (16). When arterial hypertension coexists with AS, left ventricle is exposed to higher hemodynamic load caused by the increased outflow impedance by the valve stenosis, combined with various degrees of both volume and pressure overloads, characterizing arterial hypertension (21). In mild to moderate AS, LV geometry and function are more influenced by presence of co-morbidities such as arterial hypertension, obesity, metabolic syndrome and arterial stiffness, than by the AS itself (22) (23) (24). Such clustering of risk factors is associated with impaired prognosis in moderate AS, compared with the general population (25). In the SEAS study, the prevalence of abnormal LV geometry was greater in the hypertensive than in the normotensive group. Furthermore, eccentric LV hypertrophy was the most common type of LV geometry (26), suggesting a substantial volume component of arterial hypertension participating to the hemodynamic overload (21) (figure 1).

In contrast, in severe AS, LV remodeling is mainly influenced by valve obstruction, and concentric LV hypertrophy is found in the majority of patients, both in women and men (27).

Presence of arterial hypertension in AS has been associated with development of symptoms even in moderate AS, reflecting the higher global LV workload (15).

Most AS patients have normal LV systolic function when assessed by LV ejection fraction (5). A reduced LV ejection fraction can typically be found in AS patients with concomitant coronary artery disease or chronic kidney disease, and more often in men. However, LV systolic myocardial function may be reduced in AS despite presence of a normal LV ejection fraction (28), especially in the presence of concentric LV geometry. In patients with severe AS and LV hypertrophy, systolic wall stress is high and myocardial perfusion reduced, in particular in the sub-endocardium, leading to reactive and reparative fibrosis (29) (30). These myocardial changes can be diagnosed by cardiac magnetic resonance combining assessment of extracellular volume and gadolinium late enhancement imaging (31). Furthermore, myocardial function may be assessed by tissue Doppler imaging (TDI) or by speckle tracking echocardiography to detect AS patients with more advanced myocardial disease, also when ejection fraction is normal (32) (33) (34) (35). Fibrosis-related myocardial dysfunction also influences LV pump performance (stroke volume) and trans-valvular gradients (36). Low-gradient severe AS is typically associated with myocardial fibrosis and reduced pump performance, and decreased myocardial function assessed by global longitudinal strain (GLS). Arterial hypertension is associated with lower longitudinal and circumferential myocardial function in moderate to severe AS (37). Reduced myocardial function by GLS may also be found in non-severe AS when hypertension-associated LV hypertrophy or concentric LV geometry is present (33).

EXPERT PANEL CONSENSUS, BOX 2

➤ **Left ventricular (LV) mass and assessment of LV hypertrophy in aortic stenosis (AS) patients should be part of risk assessment**

➤ **Assessment of global longitudinal strain may be considered to identify**

hypertensive AS patients with reduced myocardial function, especially when decision making might be influenced.

Grading aortic stenosis in patients with concomitant arterial hypertension

Current guidelines acknowledge the high prevalence of arterial hypertension especially in the elderly and recommend avoiding AS severity evaluation in the presence of uncontrolled BP at the time of echocardiography (5). Furthermore, current guidelines recommend to record BP at the time of the echocardiographic examination to facilitate comparison with earlier examinations and to repeat assessment of AS severity in patients with arterial hypertension when BP is controlled (5). These recommendations are based on the evidence that high BP affects measures of AS severity.

In a cohort study of patients with moderate or severe AS, those with increased systemic vascular resistance had higher systemic BP, lower stroke index, lower trans-valvular flow rate, and lower cardiac index, when stratified by effective orifice area and other measures of AS severity (38).

In an animal experiment, fixed supra-aortic stenosis was created and thereafter systemic BP was augmented by thoracic banding or phenylephrine infusion. Pressure gradient across the fixed supra-aortic stenosis decreased during hypertension, while calculated stenotic area did not. Mean trans-valvular flow rate also decreased, although stroke volume did not. There was a strong effect of systemic hypertension on peak-to-peak catheter gradients, which decreased massively in presence of severely elevated BP in spite of the continuing presence of a severe AS (39). Thus, in this experimental model, severe arterial hypertension masked identification of severe AS when assessed based upon trans-valvular pressure gradient.

In a small study of 22 patients with AS, handgrip or phenylephrine infusion was used to increase systemic BP (40). While stroke volume and mean trans-valvular pressure gradient did not

change substantially, mean trans-valvular flow rate decreased, and calculated valve area slightly decreased. The latter observation is difficult to explain and a plot of change in valve area versus change in mean BP showed only a weak correlation, suggesting that the influence of BP on grading of AS may vary.

In hypertensive patients with low gradient severe AS (area $<1 \text{ cm}^2$) with acute lowering of BP with sodium nitroprusside to low-normal range values, Gorlin formula-calculated aortic valve area increased (41); also stroke volume, cardiac index, and trans-valvular gradients increased slightly. Accordingly, in the presence of elevated BP, AS severity assessment should be done also using flow-dependent indices and estimation of aortic valve area in patients with discordantly graded AS (figure 1). Presence of tachycardia may impact echocardiographic assessment of AS, particularly in case of atrial fibrillation, more common among hypertensive patients. Heart rate should be recorded and preferably controlled before echocardiographic assessment of AS.

EXPERT PANEL CONSENSUS, BOX 3

- **Blood pressure (BP) and heart rate should be taken at the time of echocardiographic examination**

- **A well-controlled BP and heart rate is critical for reliable assessment of aortic stenosis (AS) severity.**

- **High cuff blood pressure values are associated with frequent underestimation of AS severity based on trans-aortic gradients, whereas aortic valve area is less affected. Continuity equation should be always used together with gradient assessment.**

Impact of hypertension on decision making for aortic valve replacement and prognosis in patients with AS

Concomitant arterial hypertension in AS is associated with a 2-fold higher mortality even in patients with non-severe AS (16). The risk for concomitant coronary artery disease and hospitalization for heart failure is also higher in AS patients when arterial hypertension coexists (16). Patients with combined arterial hypertension and AS develop symptoms earlier during AS progression (15). Arterial hypertension and uncontrolled BP can impact the timing of intervention in AS, mainly due to underestimation of its severity and, consequently delayed referral for valve replacement (5) (39) (40) (41) (42). The increased LV pressure overload in uncontrolled hypertension (38) (43), contributes to excessive concentric LV geometry and hypertrophy and the consequent reduction in cavity size and in diastolic function, impairs LV filling. Therefore, the consequences of systemic hypertension in AS increases the likelihood of development of low-flow low-gradient AS with preserved ejection fraction (paradoxical low-flow low-gradient aortic stenosis). The low-flow status results in low trans-valvular gradients further contributing to underestimation of AS severity and to the consequent potential delay in treatment. However, patients are usually symptomatic, with shortness of breath occurring early in the course of the disease because of high LV filling pressures, resulting in high left atrial pressures and pulmonary congestion. Symptoms will prompt detailed full evaluation of AS severity in order to determine the need for intervention. In this regard natriuretic peptides can also be useful to determine optimal timing for intervention (5).

Arterial hypertension associated with AS can impact prognosis (42) by further promoting LV hypertrophy with consequent irreversible myocardial fibrosis. Presence of LV hypertrophy in mild to moderate AS and presence of inappropriately high LV mass in severe AS have been associated with higher mortality and development of heart failure (44) (45). The systolic LV overload from combined AS and arterial impedance due to arterial hypertension is estimated by calculating the valvulo-arterial impedance. High valvulo-arterial impedance was found to be associated with increased mortality in a retrospective study of patients with asymptomatic, moderate-to-severe AS (36). It was also found to predict a higher rate of major non-fatal

cardiovascular events and aortic valve events (but not mortality) in patients with only mild to moderate AS, independent of arterial hypertension, LV ejection fraction, female gender, age, abnormal LV geometry and AS severity (46). Concomitant arterial hypertension possibly contributed to the poor long-term prognosis in moderate AS recently reported from the National Echocardiography Database Australia (47). However, neither BP nor history of arterial hypertension was included in their analysis.

EXPERT PANEL CONSENSUS, BOX 4

- **Patients with low flow - low gradient aortic stenosis (AS) should be referred to Heart Valve Clinics for expert evaluation**
 - **Symptomatic hypertensive AS patients also should be promptly referred to Heart Valve Clinics**
-

Treatment of arterial hypertension in AS

Current guidelines on the management of valvular heart disease emphasize the need for treatment of concomitant arterial hypertension in patients with AS, ensuring frequent assessment of patients aimed at implementing tailored drug choice and titration to avoid hypotension (5) (17) (48). However, BP control in elderly subjects with AS is often challenging in real life, and many patients remain uncontrolled with deleterious consequences for LV function and outcome, whereas hypotension is rarely seen. A post-hoc analysis from the SEAS study reported a systolic BP of 130–139 mm Hg and a diastolic BP of 70–90 mm Hg to be associated with the lowest rate of cardiovascular morbidity and all-cause mortality across all age groups during 4 years of follow-up (49), consistent with the general indications from the 2018 ESC/ESH Guidelines on arterial hypertension (15). Of note, the SEAS study did not include patients with known cardiovascular disease or diabetes.

The risk for hypotension is increased in patients with symptomatic, severe AS and systolic LV dysfunction (49) (50). Also, there is circumstantial evidence that an achieved systolic BP below 120 mm Hg or a diastolic BP below 70 mm Hg in high-risk cardiovascular patients (including diabetes and coronary artery disease) is associated with an increased risk for adverse cardiovascular events (51) (52) (53) (54). *Thus, although antihypertensive treatment in AS patients in general should follow the guideline recommendations for management of arterial hypertension, (15) (53) care should be taken to avoid hypotension. Furthermore, in patients with severe AS, symptomatic AS or known heart failure or LV systolic dysfunction, antihypertensive treatment should follow expert evaluation at Heart Valve Clinics in the individual patient.*

Initiating drug treatment for arterial hypertension in asymptomatic patients with AS with a BP of $\geq 140/90$ mm Hg ($\geq 160/90$ mm Hg in patients >80 years) is reasonable. Treatment should be started with low doses followed by a personalized titration. A target BP $<140/90$ mm Hg is recommended for most patients, if tolerated (with no age restriction), while aiming at a BP target $<120/70$ mm Hg is not recommended. Although a target BP $<130/80$ mm Hg has been suggested for some patients with arterial hypertension (including patients with concomitant cardiovascular disease) (55) (56) this remains to be demonstrated in patients with AS. ABPM might be particularly useful to ensure smooth BP control over 24 hours.

Neuroendocrine activation is well demonstrated in AS, although the molecular mechanisms in combined hypertension and AS are incompletely studied. Sympathetic nervous system activation and increased expression of angiotensin II and angiotensin converting enzyme have been documented in AS (57) (58). In particular angiotensin II was demonstrated to induce aortic valves thickening, endothelial disruption and accumulation of myofibroblasts in an experimental animal model (59). In humans, activation of the renin-angiotensin-aldosterone system (RAAS) in patients with AS is related to the development of LV hypertrophy and myocardial fibrosis (60) (figure 1). Reducing LV hypertrophy in the treatment of arterial hypertension has important prognostic

implications, and drugs blocking the RAAS may be a preferred therapeutic option (61). These drugs are the best studied antihypertensive medications in patients with AS, although randomized controlled studies in this context are limited and small. In patients with symptomatic severe AS, the angiotensin converting enzyme (ACE) inhibitor enalapril was well tolerated compared to placebo and improved exercise tolerance and dyspnea level; however hypotension was more common in patients with congestive heart failure with LV dysfunction (50). Compared with placebo, in patients with severe AS, the ACE inhibitor trandolapril was safe and improved hemodynamic LV load (62). Bull et al. reported positive effects of the ACE inhibitor ramipril over placebo on the regression of LV hypertrophy in moderate to severe AS (63). In another small study, the angiotensin receptor blockers (ARB) candesartan failed to show a beneficial effect on LV geometry, function, or symptoms compared to placebo in patients with severe symptomatic AS, despite being well-tolerated (64).

These findings are supported by observational data showing that blocking RAAS is safe and effective in reducing BP and LV mass, and is associated with lower CV events and all-cause mortality, independent of the severity of valve disease (65) (66). Thus, ACE-inhibitors or ARB should be the preferred antihypertensive treatment in patients with AS and concomitant arterial hypertension.

Hypertension in AS augments myocardial oxygen consumption, due to increased heart rate and BP, predisposing to myocardial ischemia and heart failure. Theoretically, reducing sympathetic activation may improve the coupling of stroke work and oxygen consumption at myocardial level (67). Small retrospective studies have demonstrated that also use of beta-blockers is associated with improved survival in patients with severe symptomatic AS (68). In addition, in a small randomized controlled trial in asymptomatic patients with moderate AS (69), treatment with metoprolol was related to improved LV hemodynamics, lowering afterload and oxygen consumption. Also, a post-hoc analysis from the SEAS study suggests that use of beta blockers in patients with asymptomatic mild-to-moderate AS is safe and associated with improved survival

(70). Thus, beta-blockers may be indicated in hypertensive patients with AS, especially when concomitant compelling indications exist, such as coronary artery disease or arrhythmias.

Treatment with vasodilators has been a concern in patients with AS. The outdated view that antihypertensive drug treatment might result in reduced cardiac output (because valvular obstruction is the dominant cause of increased LV load) has not been corroborated in studies of medical therapy in AS patients. In the acute setting, small studies, mainly involving patients with low gradient AS, have demonstrated safety and improved hemodynamics with sodium nitroprusside infusion (41) (71). However, no studies are available on long term antihypertensive therapy with vasodilators (such as calcium channel blockers or nitrates) and outcome in patients with AS, and these drug classes should therefore not be considered first line choices in AS patients with arterial hypertension. Noteworthy, alpha-blockers were the only antihypertensive treatment in the SEAS study associated with higher risk of ischemic cardiovascular events (16). We advise that antihypertensive treatment with diuretics should be used carefully in patients with concentric geometry and small LV cavity, because decreased volumes can result in a fall in cardiac output.

Medical management of AS patients with bicuspid aortic valve and ascending aorta dilatation requires aggressive BP control with β -Blockers and either ACE inhibitors or ARB as first-line agents (72).

EXPERT PANEL CONSENSUS, BOX 5

- **Antihypertensive drug treatment should be initiated in patients with aortic stenosis (AS) at a blood pressure (BP) $\geq 140/90$ mm Hg ($\geq 160/90$ mm Hg in patients >80 years).**
 - **A target BP of 130–139/80–90 mm Hg is advisable in most patients, if well tolerated**
 - **A BP target $<120/70$ mm Hg should be avoided.**
-
- **Angiotensin converting enzyme inhibitors or angiotensin receptor blockers should be**
-

considered as first line therapy for antihypertensive treatment.

- **Beta-blockers may be considered in hypertensive patients with AS and concomitant compelling indications such as coronary artery disease or arrhythmias.**
-

Peri-operative management of hypertension in patients with AS

The risk profile of patients undergoing aortic valve replacement (AVR) has worsened over time. Patients are older and present with higher prevalence of arterial hypertension (73) (74). Pre-procedural arterial hypertension is a predictor of increased mortality after surgical AVR (75). In patients with severe AS presenting severe pre-intervention BP elevation, BP control should be pursued using RAAS blockers and beta blockers, if indicated. In patients presenting with severe BP elevation and acute decompensated HF treatment should be promptly pursued according to current guidelines (76) (77).

Also post-procedural uncontrolled arterial hypertension is detrimental. AVR often causes hemodynamic changes with increased BP that can challenge post-procedural care (78) (79). Similarly, systolic BP can rise immediately after TAVI (80). About half of the patients have a rise in systolic BP, necessitating immediate and long-term antihypertensive treatment (81). Peri- and post-procedural care are challenging in these patients, as TAVI is generally performed under conscious sedation that does not allow the tight hemodynamic control achievable under general anesthesia (82) (83) (84). The rise in BP after TAVI is associated with greater increase in both stroke volume and cardiac output, and better myocardial contractile reserve than in case of conventional surgery, even in patients with reduced LV function at baseline (67) (81). Systemic arterial load changes rapidly after TAVI (85). These acute changes include an immediate increase in forward and reflecting pressure waves in the aorta, an increase in central aortic systolic BP and vascular impedance, leading to augmented arterial load. In addition, the abrupt pressure rise

immediately after valve deployment might result in severe pulmonary edema. In patients who underwent surgical AVR BP control is obtained under general anesthesia, using parenteral drugs.

BP response and prognostic implications following AVR can differ among patients. In the PARTNER I trial, a combined post-procedural systolic BP <130 mm Hg and high arterial load 30 days after TAVI, was associated with more symptoms of heart failure and angina pectoris, and higher 1-year mortality (86). This could be explained, because lack of increase in BP after TAVI is possibly a proxy of compromised LV function (e.g. lack of contractile reserve), vascular stiffness and/or incident vascular complications (bleedings) (81). A post-hoc analysis from the Placement of AoRTic TraNscathetER Valve (PARTNER) Trial 2 study and registries including 3979 patient with severe, symptomatic AS treated with trans-catheter aortic valve implantation (TAVI), baseline treatment with ACE inhibitors or ARB was associated with a 32% lower risk of 2-year all-cause and cardiovascular mortality (87). Once severe AS is resolved following surgical AVR or TAVI, guideline-recommended BP control should be pursuit (17). Treatment with RAAS inhibition, following surgical AVR or TAVI is associated with reduction of LV mass and lower CV mortality (88) (89).

EXPERT PANEL CONSENSUS, BOX 6

- **Blood pressure (BP) should be optimally controlled before aortic valve replacement (AVR), irrespective of the chosen procedure (surgical or trans-catheter valve replacement).**

- **BP should be carefully managed in the early post-operative phase, because the increase in systolic BP after AVR may induce pulmonary edema and acute heart failure**

- **Arterial hypertension in stabilized patients after AVR should be managed according**

to guidelines, to reduce morbidity and mortality.

References

1. **Thaden JJ, Nkomo VT, Enriquez-Sarano M.** The global burden of aortic stenosis. *Prog Cardiovasc Dis.* 2014 May-Jun;56(6):565-71.
2. **Czarnecki A, Qiu F, Koh M, Alter DA, Austin PC, Femes SE, Tu JV, Wijeyesundera HC, Yan AT, Ko DT.** Trends in the incidence and outcomes of patients with aortic stenosis hospitalization. *Am Heart J.* 2018 May;199:144-149. .
3. **Blais S, Meloche-Dumas L, Fournier A, Dallaire F, Dahdah N.** Long-Term Risk Factors for Dilatation of the Proximal Aorta in a Large Cohort of Children With Bicuspid Aortic Valve. *Circ Cardiovasc Imaging.* 2020 Mar;13(3):e009675. .
4. **Grattan M, Prince A, Ruman R, Morgan C, Petrovic M, Hauck A, Young L, Franco-Cereceda A6, Loeys B7, Mohamed SA, Dietz H, Mital S, Fan CS, Manlihot C, Andelfinger G, Mertens L.** Predictors of Bicuspid Aortic Valve-Associated Aortopathy in Childhood: A Report From the MIBAVA Consortium. *Circ Cardiovasc Imaging.* 2020 Mar;13(3):e009717.
5. **Baumgartner H, Falk V, Bax JJ, De Bonis M, Hamm C, Holm PJ, Iung B, Lancellotti P, Lansac E, Rodriguez Muñoz D, Rosenhek R, Sjögren J, Tornos Mas P, Vahanian A, Walther T, Wendler O, Windecker S, Zamorano JL.** 2017 ESC/EACTS Guidelines for the management of valvular heart disease. *Eur Heart J.* 2017 Sep 21;38(36):2739-2791.
6. **Iung B, Delgado V, Rosenhek R, Price S, Prendergast B, Wendler O, De Bonis M, Tribouilloy C, Evangelista A, Bogachev-Prokophiev A, Apor A, Ince H, Laroche C, Popescu BA, Piérard L, Haude M, Hindricks G, Ruschitzka F, Windecker S, Bax JJ, Maggioni A, Vahan.** Contemporary Presentation and Management of Valvular Heart Disease: The EURObservational Research Programme Valvular Heart Disease II Survey. *Circulation* 2019;40:1156-1169.
7. **Eveborn GW, Schirmer H, Heggelund G, Lunde P, Rasmussen K.** The evolving epidemiology of valvular aortic stenosis. the Tromsø study. *Heart.* 2013 Mar;99(6):396-400. .
8. **Pate, GE.** Association between aortic stenosis and hypertension. *J Heart Valve Dis* 2002; 11:612–614.
9. **Stewart BF1, Siscovick D, Lind BK, Gardin JM, Gottdiener JS, Smith VE, Kitzman DW, Otto CM.** Clinical factors associated with calcific aortic valve disease. *Cardiovascular Health Study. J Am Coll Cardiol.* 1997;29:630e634.
10. **Kazem Rahimi, Hamid Mohseni, Amit Kiran, Jenny Tran, Milad Nazarzadeh, Fatemeh Rahimian, Mark Woodward, Terence Dwyer, Stephen MacMahon, Catherine M Otto.** Elevated blood pressure and risk of aortic valve disease: a cohort analysis of 5.4 million UK adults. *Eur Heart J.* 2018 Oct 14; 39(39): 3596–3603. .
11. **Linhartova K, Filipovsky J, Cerbak R, Sterbakova G, Hanisova I, Beranek V.** Severe aortic stenosis and its association with hypertension: analysis of clinical and echocardiographic parameters. *Blood Press* 2007; 16:122–128.
12. **Nkomo VT, Gardin JM, Skelton TN, Gottdiener JS, Scott CG, Enriquez-Sarano M.** Burden of valvular heart diseases: a population-based study. *Lancet.* 2006 Sep 16;368(9540):1005-11.
13. **Iwata S, Russo C, Jin Z, Schwartz JE, Homma S, Elkind MS, Rundek T, Sacco RL, Di Tullio MR.** Higher ambulatory blood pressure is associated with aortic valve calcification in the elderly: a population-based study. *Hypertension* 2013;61:55-60.

14. **Tastet L, Capoulade R, Clavel MA, Larose É, Shen M, Dahou A, Arsenault M, Mathieu P, Bédard É, Dumesnil JG, Tremblay A, Bossé Y, Després JP, Pibarot P.** Systolic hypertension and progression of aortic valve calcification in patients with aortic stenosis: results from the PROGRESSA study. *Eur Heart J Cardiovasc Imaging* 2017;18:70-8.
15. **Antonini-Canterin F, Huang G, Cervesato E, Faggiano P, Pavan D, Piazza R, Nicolosi GL.** Symptomatic aortic stenosis: does systemic hypertension play an additional role? *Hypertension*. 2003 Jun;41(6):1268-72.
16. **Rieck ÅE, Cramariuc D, Boman K, Gohlke-Bärwolf C, Staal EM, Lønnebakken MT, Rossebø AB, Gerdt E.** Hypertension in aortic stenosis: implications for left ventricular structure and cardiovascular events. *Hypertension*. 2012 Jul;60(1):90-7.
17. **Williams B, Mancia G, Spiering W, Agabiti Rosei E, Azizi M, Burnier M, Clement DL, Coca A, de Simone G, Dominiczak A, Kahan T, Mahfoud F, Redon J, Ruilope L, Zanchetti A, Kerins M, Kjeldsen SE, Kreutz R, Laurent S, Lip GYH, McManus R, Narkiewicz K, Ruschi.** 2018 ESC/ESH Guidelines for the management of arterial hypertension: The Task Force for the management of arterial hypertension of the European Society of Cardiology and the European Society of Hypertension: The Task Force for the management of arterial h. *Eur Heart J*. 2018 Sep 1;39(33):3021-3104.
18. **O'Brien E, Parati G, Stergiou G, Asmar R, Beilin L, Bilo G, Clement D, de la Sierra A, de Leeuw P, Dolan E, Fagard R, Graves J, Head GA, Imai Y, Kario K, Lurbe E, Mallion JM, Mancia G, Mengden T, Myers M, Ogedegbe G, Ohkubo T, Omboni S, Palatini P, Redon.** European Society of Hypertension position paper on ambulatory blood pressure monitoring. *J Hypertens*. 2013 Sep;31(9):1731-68.
19. **Parati G, Stergiou G, O'Brien E, Asmar R, Beilin L, Bilo G, Clement D, de la Sierra A, de Leeuw P, Dolan E, Fagard R, Graves J, Head GA, Imai Y, Kario K, Lurbe E, Mallion JM, Mancia G, Mengden T, Myers M, Ogedegbe G, Ohkubo T, Omboni S, Palatini P, Redon.** European Society of Hypertension practice guidelines for ambulatory blood pressure monitoring. *J Hypertens*. 2014 Jul;32(7):1359-66.
20. **Bahlmann E, Cramariuc D, Minners J, Lønnebakken MT, Ray S, Gohlke-Baerwolf C, Nienaber CA, Jander N, Seifert R, Chambers JB, Kuck KH, Gerdt E.** Small aortic root in aortic valve stenosis: clinical characteristics and prognostic implications. *Eur Heart J Cardiovasc Imaging*. 2017 Apr 1;18(4):404-412.
21. **de Simone G, Izzo R, Aurigemma GP, De Marco M, Rozza F, Trimarco V, Stabile E, De Luca N, Trimarco B.** Cardiovascular risk in relation to a new classification of hypertensive left ventricular geometric abnormalities. *J Hypertens*. 2015 Apr;33(4):745-54; .
22. **Rogge BP, Cramariuc D, Lønnebakken MT, Gohlke-Bärwolf C, Chambers JB, Boman K, Gerdt E.** Effect of overweight and obesity on cardiovascular events in asymptomatic aortic stenosis: a SEAS substudy (Simvastatin Ezetimibe in Aortic Stenosis). *J Am Coll Cardiol*. 2013 Oct 29;62(18):1683-1690.
23. **Pagé A, Dumesnil JG, Clavel MA, Chan KL, Teo KK, Tam JW, Mathieu P, Després JP, Pibarot P.** Metabolic syndrome is associated with more pronounced impairment of left ventricle geometry and function in patients with calcific aortic stenosis: a substudy of the ASTRONOMER (Aortic Stenosis Progression Observation Measuring Effects of Rosuvastatin). *J Am Coll Cardiol*. 2010 Apr 27;55(17):1867-74.
24. **Bahlmann E, Cramariuc D, Saeed S, Chambers JB, Nienaber CA, Kuck KH, Lønnebakken MT, Gerdt E.** Low systemic arterial compliance is associated with increased cardiovascular morbidity and mortality in aortic valve stenosis. *Heart*. 2019 May 15. pii: heartjnl-2018-314386. .
25. **Delesalle G, Bohbot Y, Rusinaru D, Delpierre Q, Maréchaux S, Tribouilloy C.** Characteristics and Prognosis of Patients With Moderate Aortic Stenosis and Preserved Left Ventricular Ejection Fraction. *J Am Heart Assoc*. 2019 Mar 19;8(6):e011036. .

26. **Rieck AE, Cramariuc D, Staal EM, Rossebø AB, Wachtell K, Gerdtts E.** Impact of hypertension on left ventricular structure in patients with asymptomatic aortic valve stenosis (a SEAS substudy). *J Hypertens.* 2010;28:377–383;.
27. **Cramariuc D, Rogge BP, Lønnebakken MT, Boman K, Bahlmann E, Gohlke-Bärwolf C, Chambers JB, Pedersen TR, Gerdtts E.** Sex differences in cardiovascular outcome during progression of aortic valve stenosis. *Heart.* 2015 Feb;101(3):209-14. .
28. **Ballo P, Mondillo S, Motto A, Faraguti SA.** Left ventricular midwall mechanics in subjects with aortic stenosis and normal systolic chamber function. . *J Heart Valve Dis.* 2006 Sep;15(5):639-50. .
29. **Heymans S, Schroen B, Vermeersch P, Milting H, Gao F, Kassner A, Gillijns H, Herijgers P, Flameng W, Carmeliet P, Van de Werf F, Pinto YM, Janssens S.** Increased cardiac expression of tissue inhibitor of metalloproteinase-1 and tissue inhibitor of metalloproteinase-2 is related to cardiac fibrosis and dysfunction in the chronic pressure-overloaded human heart. *Circulation.* 2005 Aug 23;112(8):1136-44.
30. **KT, Weber.** Fibrosis and hypertensive heart disease. *Curr Opin Cardiol.* 2000 Jul;15(4):264-72.
31. **Chin CWL, Everett RJ, Kwiecinski J, Vesey AT, Yeung E, Esson G, Jenkins W, Koo M, Mirsadraee S, White AC, Japp AG, Prasad SK, Semple S, Newby DE, Dweck MR.** Myocardial Fibrosis and Cardiac Decompensation in Aortic Stenosis. *JACC Cardiovasc Imaging.* 2017 Nov;10(11):1320-1333.
32. **Lang RM, Badano LP, Mor-Avi V, Afilalo J, Armstrong A, Ernande L, Flachskampf FA, Foster E, Goldstein SA, Kuznetsova T, Lancellotti P, Muraru D, Picard MH, Rietzschel ER, Rudski L, Spencer KT, Tsang W, Voigt JU.** Recommendations for cardiac chamber quantification by echocardiography in adults: an update from the American Society of Echocardiography and the European Association of Cardiovascular Imaging. *Eur Heart J Cardiovasc Imaging.* 2015 Mar;16(3):233-70.
33. **Cramariuc D, Gerdtts E, Davidsen ES, Segadal L, Matre K.** Myocardial deformation in aortic valve stenosis: relation to left ventricular geometry. *Heart.* 2010 Jan;96(2):106-12.
34. **Weidemann F, Herrmann S, Störk S, Niemann M, Frantz S, Lange V, Beer M, Gattenlöhner S, Voelker W, Ertl G, Strotmann JM.** Impact of myocardial fibrosis in patients with symptomatic severe aortic stenosis. *Circulation.* 2009 Aug 18;120(7):577-84. .
35. **Ng AC, Delgado V, Bertini M, Antoni ML, van Bommel RJ, van Rijnsoever EP, van der Kley F, Ewe SH, Witkowski T, Auger D, Nucifora G, Schuijf JD, Poldermans D, Leung DY, Schalij MJ, Bax JJ.** Alterations in multidirectional myocardial functions in patients with aortic stenosis and preserved ejection fraction: a two-dimensional speckle tracking analysis. *Eur Heart J.* 2011 Jun;32(12):1542-50.
36. **Lancellotti P, Donal E, Magne J, O'Connor K, Moonen ML, Cosyns B, Pierard LA.** Impact of global left ventricular afterload on left ventricular function in asymptomatic severe aortic stenosis: a two-dimensional speckle-tracking study. *Eur J Echocardiogr.* 2010 Jul;11(6):537-43.
37. **Tadic M, Cuspidi C, Pencic B, Ivanovic B, Grassi G, Kocijancic V, Celic V.** The impact of arterial hypertension on left ventricular strain in patients with aortic stenosis and preserved ejection fraction. *J Hypertens.* 2018 Dec 11. doi: 10.1097/HJH.0000000000001963.
38. **Briand M, Dumesnil JG, Kadem L, Tongue AG, Rieu R, Garcia D, Pibarot P.** Reduced systemic arterial compliance impacts significantly on left ventricular afterload and function in aortic stenosis: implications for diagnosis and treatment. *J Am Coll Cardiol.* 2005 Jul 19;46(2):291-8.
39. **Kadem L, Dumesnil JG, Rieu R, Durand LG, Garcia D, Pibarot P.** Impact of systemic hypertension on the assessment of aortic stenosis. *Heart.* 2005 Mar;91(3):354-61.

40. **Little SH, Chan KL, Burwash IG.** Impact of blood pressure on the Doppler echocardiographic assessment of severity of aortic stenosis. *Heart*. 2007 Jul;93(7):848-55. .
41. **Eleid MF, Nishimura RA, Sorajja P, Borlaug BA.** Systemic hypertension in low-gradient severe aortic stenosis with preserved ejection fraction. *Circulation*. 2013 Sep 17;128(12):1349-53. .
42. **Lindman BR, Otto CM.** Time to treat hypertension in patients with aortic stenosis. *Circulation*. 2013 Sep 17;128(12):1281-3.
43. **Hachicha Z, Dumesnil JG, Bogaty P, Pibarot P.** Paradoxical low-flow, low-gradient severe aortic stenosis despite preserved ejection fraction is associated with higher afterload and reduced survival. *Circulation*. 2007 Jun 5;115(22):2856-64.
44. **Gerdts E, Rossebø AB, Pedersen TR, Cioffi G, Lønnebakken MT, Cramariuc D, Rogge BP, Devereux RB.** Relation of Left Ventricular Mass to Prognosis in Initially Asymptomatic Mild to Moderate Aortic Valve Stenosis. *Circ Cardiovasc Imaging*. 2015 Nov;8(11):e003644.
45. **Cioffi G, de Simone G, Cramariuc D, Mureddu GF, Gerdts E.** Inappropriately high left-ventricular mass in asymptomatic mild-moderate aortic stenosis. *J Hypertens*. 2012 Feb;30(2):421-8. .
46. **Rieck AE, Gerdts E, Lønnebakken MT, Bahlmann E, Cioffi G, Gohlke-Bärwolf C, Ray S, Cramariuc D.** Global left ventricular load in asymptomatic aortic stenosis: covariates and prognostic implication (the SEAS trial). *Cardiovasc Ultrasound*. 2012 Nov 5;10:43. .
47. **Strange G, Stewart S, Celermajer D, Prior D, Scalia GM, Marwick T, Ilton M, Joseph M, Codde J, Playford D.** Poor Long-Term Survival in Patients With Moderate Aortic Stenosis. *J Am Coll Cardiol*. 2019 Oct 15;74(15):1851-1863. .
48. **Nishimura RA, Otto CM, Bonow RO, Carabello BA, Erwin JP 3rd, Guyton RA, O'Gara PT, Ruiz CE, Skubas NJ, Sorajja P, Sundt TM 3rd, Thomas JD.** 2014 AHA/ACC Guideline for the Management of Patients With Valvular Heart Disease: a report of the American College of Cardiology/American Heart Association Task Force on Practice Guidelines. *Circulation*. 2014 Jun 10;129(23):e521-643. .
49. **Nielsen OW, Sajadieh A, Sabbah M, Greve AM, Olsen MH, Boman K, Nienaber CA, Kesäniemi YA, Pedersen TR, Willenheimer R, Wachtell K.** Assessing Optimal Blood Pressure in Patients With Asymptomatic Aortic Valve Stenosis: The Simvastatin Ezetimibe in Aortic Stenosis Study (SEAS). *Circulation*. 2016 Aug 9;134(6):455-68. .
50. **Chockalingam A, Venkatesan S, Subramaniam T, Jagannathan V, Elangovan S, Alagesan R, Gnanavelu G, Dorairajan S, Krishna BP, Chockalingam V.** Safety and efficacy of angiotensin-converting enzyme inhibitors in symptomatic severe aortic stenosis: Symptomatic Cardiac Obstruction-Pilot Study of Enalapril in Aortic Stenosis (SCOPE-AS). *Am Heart J*. 2004 Apr;147(4):E19.
51. **Messerli FH, Mancía G, Conti CR, Hewkin AC, Kupfer S, Champion A, Kolloch R, Benetos A, Pepine CJ.** Dogma disputed: can aggressively lowering blood pressure in hypertensive patients with coronary artery disease be dangerous? *Ann Intern Med*. 2006 Jun 20;144(12):884-93.
52. **Vidal-Petiot E, Ford I, Greenlaw N, Ferrari R, Fox KM, Tardif JC, Tendera M, Tavazzi L, Bhatt DL, Steg PG.** Cardiovascular event rates and mortality according to achieved systolic and diastolic blood pressure in patients with stable coronary artery disease: an international cohort study. *Lancet*. 2016 Oct 29;388(10056):2142-2152.
53. **Böhm M, Schumacher H, Teo KK, Lonn EM, Mahfoud F, Mann JFE, Mancía G, Redon J, Schmieder RE, Sliwa K, Weber MA, Williams B, Yusuf S.** Achieved blood pressure and cardiovascular outcomes in high-risk patients: results from ONTARGET and TRANSCEND trials. *Lancet*. 2017 Jun 3;389(10085):2226-2237.

54. **Böhm M, Schumacher H, Teo KK, Lonn E, Mahfoud F, Mann JFE, Mancía G, Redon J, Schmieder R, Weber M, Sliwa K, Williams B, Yusuf S.** Achieved diastolic blood pressure and pulse pressure at target systolic blood pressure (120-140 mmHg) and cardiovascular outcomes in high-risk patients: results from ONTARGET and TRANSCEND trials. *Eur Heart J.* 2018 Sep 1;39(33):3105-3114.
55. **Xie X, Atkins E, Lv J, Bennett A, Neal B, Ninomiya T, Woodward M, MacMahon S, Turnbull F, Hillis GS, Chalmers J, Mant J, Salam A, Rahimi K, Perkovic V, Rodgers A.** Effects of intensive blood pressure lowering on cardiovascular and renal outcomes: updated systematic review and meta-analysis. *Lancet.* 2016 Jan 30;387(10017):435-43. .
56. **Reboussin DM, Allen NB, Griswold ME, Guallar E, Hong Y, Lackland DT, Miller EPR 3rd, Polonsky T, Thompson-Paul AM, Vupputuri S.** Systematic Review for the 2017 ACC/AHA/AAPA/ABC/ACPM/AGS/APhA/ASH/ASPC/NMA/PCNA Guideline for the Prevention, Detection, Evaluation, and Management of High Blood Pressure in Adults: A Report of the American College of Cardiology/American Heart Association. *Hypertension.* 2018 Jun;71(6):e116-e135. .
57. **Helske S, Lindstedt KA, Laine M, Mäyränpää M, Werkkala K, Lommi J, Turto H, Kupari M, Kovanen PT.** Induction of local angiotensin II-producing systems in stenotic aortic valves. *J Am Coll Cardiol.* 2004 Nov 2;44(9):1859-66.
58. **Peltonen T, Näpänkangas J, Ohtonen P, Aro J, Peltonen J, Soini Y, Juvonen T, Satta J, Ruskoaho H, Taskinen P.** (Pro)renin receptors and angiotensin converting enzyme 2/angiotensin-(1-7)/Mas receptor axis in human aortic valve stenosis. *Atherosclerosis.* 2011 May;216(1):35-43. .
59. **Fujisaka T, Hoshiga M, Hotchi J, Takeda Y, Jin D, Takai S, Hanafusa T, Ishizaka N.** Angiotensin II promotes aortic valve thickening independent of elevated blood pressure in apolipoprotein-E deficient mice. *Atherosclerosis.* 2013 Jan;226(1):82-7. .
60. **Fielitz J, Hein S, Mitrovic V, Pregla R, Zurbrügg HR, Warnecke C, Schaper J, Fleck E, Regitz-Zagrosek V.** Activation of the cardiac renin-angiotensin system and increased myocardial collagen expression in human aortic valve disease. *J Am Coll Cardiol.* 2001 Apr;37(5):1443-9.
61. **Jekell A, Nilsson PM, Kahan T.** Treatment of Hypertensive Left Ventricular Hypertrophy. *Curr Pharm Des.* 2018;24(37):4391-4396. .
62. **Dalsgaard M, Iversen K, Kjaergaard J, Grande P, Goetze JP, Clemmensen P, Hassager C.** Short-term hemodynamic effect of angiotensin-converting enzyme inhibition in patients with severe aortic stenosis: a placebo-controlled, randomized study. *Am Heart J.* 2014 Feb;167(2):226-34. .
63. **Bull S, Loudon M, Francis JM, Joseph J, Gerry S, Karamitsos TD, Prendergast BD, Banning AP, Neubauer S, Myerson SG.** A prospective, double-blind, randomized controlled trial of the angiotensin-converting enzyme inhibitor Ramipril In Aortic Stenosis (RIAS trial). *Eur Heart J Cardiovasc Imaging.* 2015 Aug;16(8):834-41.
64. **Helske-Suihko S, Laine M, Lommi J, Kaartinen M, Werkkala K, Kovanen PT, Kupari M.** Is blockade of the Renin-Angiotensin system able to reverse the structural and functional remodeling of the left ventricle in severe aortic stenosis? *J Cardiovasc Pharmacol.* 2015 Mar;65(3):233-40.
65. **Nadir MA, Wei L, Elder DH, Libianto R, Lim TK, Pauriah M, Pringle SD, Doney AD, Choy AM, Struthers AD, Lang CC.** Impact of renin-angiotensin system blockade therapy on outcome in aortic stenosis. *J Am Coll Cardiol.* 2011 Aug 2;58(6):570-6. .

66. **Bang CN, Greve AM, Køber L, Rossebø AB, Ray S, Boman K, Nienaber CA, Devereux RB, Wachtell K.** Renin-angiotensin system inhibition is not associated with increased sudden cardiac death, cardiovascular mortality or all-cause mortality in patients with aortic stenosis. *Int J Cardiol.* 2014 Aug 20;175(3):492-8.
67. **Beanlands RS, Nahmias C, Gordon E, Coates G, deKemp R, Firnau G, Fallen E.** The effects of beta(1)-blockade on oxidative metabolism and the metabolic cost of ventricular work in patients with left ventricular dysfunction: A double-blind, placebo-controlled, positron-emission tomography study. *Circulation.* 2000 Oct 24;102(17):2070-5.
68. **Rossi A, Temporelli PL, Cicoira M, Gaibazzi N, Cioffi G, Nistri S, Magatelli M, Tavazzi L, Faggiano P.** Beta-blockers can improve survival in medically-treated patients with severe symptomatic aortic stenosis. *Int J Cardiol.* 2015; 190():15-7.
69. **Hansson NH, Sörensen J, Harms HJ, Kim WY, Nielsen R, Tolbod LP, Frøkiær J, Bouchelouche K, Dodd KK, Sihm I, Poulsen SH, Wiggers H.** Metoprolol Reduces Hemodynamic and Metabolic Overload in Asymptomatic Aortic Valve Stenosis Patients: A Randomized Trial. *Circ Cardiovasc Imaging.* 2017 Oct; 10(10):.
70. **Bang CN, Greve AM, Rossebø AB, Ray S, Egstrup K, Boman K, Nienaber C, Okin PM, Devereux RB, Wachtell K.** Antihypertensive Treatment With β -Blockade in Patients With Asymptomatic Aortic Stenosis and Association With Cardiovascular Events. *J Am Heart Assoc.* 2017 Nov 27; 6(12):.
71. **Lloyd JW, Nishimura RA, Borlaug BA, Eleid MF.** Hemodynamic Response to Nitroprusside in Patients With Low-Gradient Severe Aortic Stenosis and Preserved Ejection Fraction. *J Am Coll Cardiol.* 2017 Sep 12;70(11):1339-1348. .
72. **Tadros TM, Klein MD, Shapira OM.** Ascending aortic dilatation associated with bicuspid aortic valve: pathophysiology, molecular biology, and clinical implications. *Circulation.* 2009 Feb 17;119(6):880-90.
73. **McLean RC, Briggs AH, Slack R, Zamvar V, Berg GA, El-Shafei H, Oldroyd KG, Pell JP.** Perioperative and long-term outcomes following aortic valve replacement: a population cohort study of 4124 consecutive patients. *Eur J Cardiothorac Surg.* 2011 Dec;40(6):1508-14.
74. **Lindman BR, Otto CM, Douglas PS, Hahn RT, Elmariah S, Weissman NJ, Stewart WJ, Ayele GM, Zhang F, Zajarias A, Maniar HS, Jilaihawi H, Blackstone E, Chinnakondepalli KM, Tuzcu EM, Leon MB, Pibarot P.** Blood Pressure and Arterial Load After Transcatheter Aortic Valve Replacement for Aortic Stenosis. *Circ Cardiovasc Imaging.* 2017 Jul;10(7). pii: e006308.
75. **Tjang YS, van Hees Y, Körfer R, Grobbee DE, van der Heijden GJ.** Predictors of mortality after aortic valve replacement. *Eur J Cardiothorac Surg.* 2007 Sep;32(3):469-74. .
76. **van den Born BH, Lip GYH, Brguljan-Hitij J, Cremer A, Segura J, Morales E, Mahfoud F, Amraoui F, Persu A, Kahan T, Agabiti Rosei E, de Simone G, Gosse P, Williams B.** ESC Council on hypertension position document on the management of hypertensive emergencies. *Eur Heart J Cardiovasc Pharmacother.* 2018 Aug 25. .
77. **Ponikowski P, Voors AA, Anker SD, Bueno H, Cleland JGF, Coats AJS, Falk V, González-Juanatey JR, Harjola VP, Jankowska EA, Jessup M, Linde C, Nihoyannopoulos P, Parissis JT, Pieske B, Riley JP, Rosano GMC, Ruilope LM, Ruschitzka F, Rutten FH, van der Meer.** 2016 ESC Guidelines for the diagnosis and treatment of acute and chronic heart failure: The Task Force for the diagnosis and treatment of acute and chronic heart failure of the European Society of Cardiology (ESC) Developed with the special contribution of. *Eur Heart J.* 2016 Jul 14;37(27):2129-2200. .

78. **Estafanous FG, Tarazi RC, Buckley S, Taylor PC.** Arterial hypertension in immediate postoperative period after valve replacement. *Br Heart J.* 1978 Jul;40(7):718-24.
79. **Layton C, Monro J, Brigden W, McDonald A, McDonald L, Weaver J.** Systemic hypertension after homograft aortic valvar replacement. A cause of late homograft failure. *Lancet.* 1973 Dec 15;2(7842):1343-7. .
80. **Gotzmann M, Lindstaedt M, Bojara W, Mügge A, Germing A.** Hemodynamic results and changes in myocardial function after transcatheter aortic valve implantation. *Am Heart J.* 2010 May;159(5):926-32.
81. **Perlman GY, Loncar S, Pollak A, Gilon D, Alcalai R, Planer D, Lotan C, Danenberg HD.** Post-procedural hypertension following transcatheter aortic valve implantation: incidence and clinical significance. *JACC Cardiovasc Interv.* 2013 May;6(5):472-8. .
82. **Guarracino F, Covello RD, Landoni G, Baldassarri R, Stefani M, Cariello C, Ruggeri L, Franco A, Gerli C, Pappalardo F, Zangrillo A.** Anesthetic management of transcatheter aortic valve implantation with transaxillary approach. *J Cardiothorac Vasc Anesth.* 2011 Jun;25(3):437-43. .
83. **Vavuranakis M, Voudris V, Vrachatis DA, Thomopoulou S, Toutouzas K, Karavolias G, Tolios I, Sbarouni E, Lazaros G, Chrysohoou C, Khoury M, Brili S, Balanika M, Moldovan C, Stefanadis C.** Transcatheter aortic valve implantation, patient selection process and procedure: two centres' experience of the intervention without general anaesthesia. *Hellenic J Cardiol.* 2010 Nov-Dec;51(6):492-500.
84. **Covello RD, Ruggeri L, Landoni G, Guarracino F, Bignami E, Gonfalini M, Virzo I, Michev I, Colombo A, Zangrillo A.** Transcatheter implantation of an aortic valve: anesthesiological management. *Minerva Anesthesiol.* 2010 Feb;76(2):100-8.
85. **Yotti R, Bermejo J, Gutiérrez-Ibañes E, Pérez Del Villar C, Mombiela T, Elízaga J, Benito Y, González-Mansilla A, Barrio A, Rodríguez-Pérez D, Martínez-Legazpi P, Fernández-Avilés F.** Systemic vascular load in calcific degenerative aortic valve stenosis: insight from percutaneous valve. *J Am Coll Cardiol.* 2015 Feb 10;65(5):423-33.
86. **Saeed S, Rajani R, Seifert R, Parkin D, Chambers JB.** Exercise testing in patients with asymptomatic moderate or severe aortic stenosis. *Heart.* 2018 Nov;104(22):1836-1842.
87. **Chen S, Redfors B, Nazif T, Kirtane A, Crowley A, Ben-Yehuda O, Kapadia S, Finn MT, Goel S, Lindman BR, Alu MC, Chau KH, Thourani VH, Vahl TP, Douglas PS, Kodali SK, Leon MB.** Impact of renin-angiotensin system inhibitors on clinical outcomes in patients with severe aortic stenosis undergoing transcatheter aortic valve replacement: an analysis of from the PARTNER 2 trial and registries. *Eur Heart J.* 2019 Nov 11. pii: ehz769.
88. **Dahl JS, Videbaek L, Poulsen MK, Pellikka PA, Veien K, Andersen LI, Haghfelt T, Møller JE.** Effect of candesartan treatment on left ventricular remodeling after aortic valve replacement for aortic stenosis. *Am J Cardiol.* 2010 Sep 1;106(5):713-9. .
89. **Rodriguez-Gabella T, Catalá P, Muñoz-García AJ, Nombela-Franco L, Del Valle R, Gutiérrez E, Regueiro A, Jimenez-Diaz VA, Ribeiro HB, Rivero F, Fernandez-Diaz JA, Pibarot P, Alonso-Briales JH, Tirado-Conte G, Moris C, Diez Del Hoyo F, Jiménez-Britez G,.** Renin-Angiotensin System Inhibition Following Transcatheter Aortic Valve Replacement. *J Am Coll Cardiol.* 2019 Aug 6;74(5):631-641.

Figure legend.

Figure 1. Main features of patients with combined arterial hypertension and aortic stenosis

Figure 2. Flow chart for management of patients with combined arterial hypertension and aortic stenosis

Figure 1



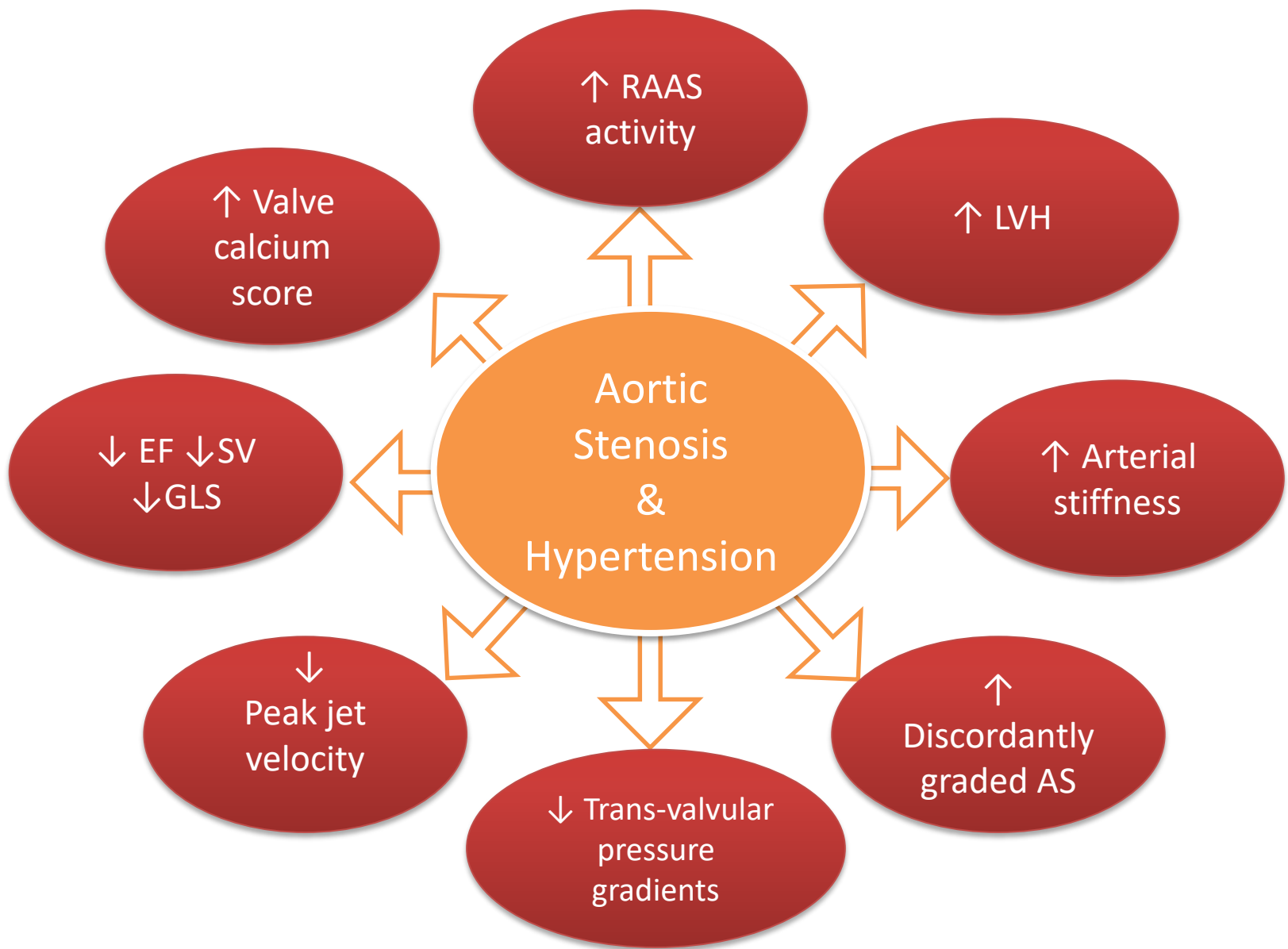

Legend: AS aortic stenosis, RAAS renin angiotensin system, LVH left ventricular hypertrophy, EF ejection fraction, SV stroke volume, GLS global longitudinal strain

Figure 2



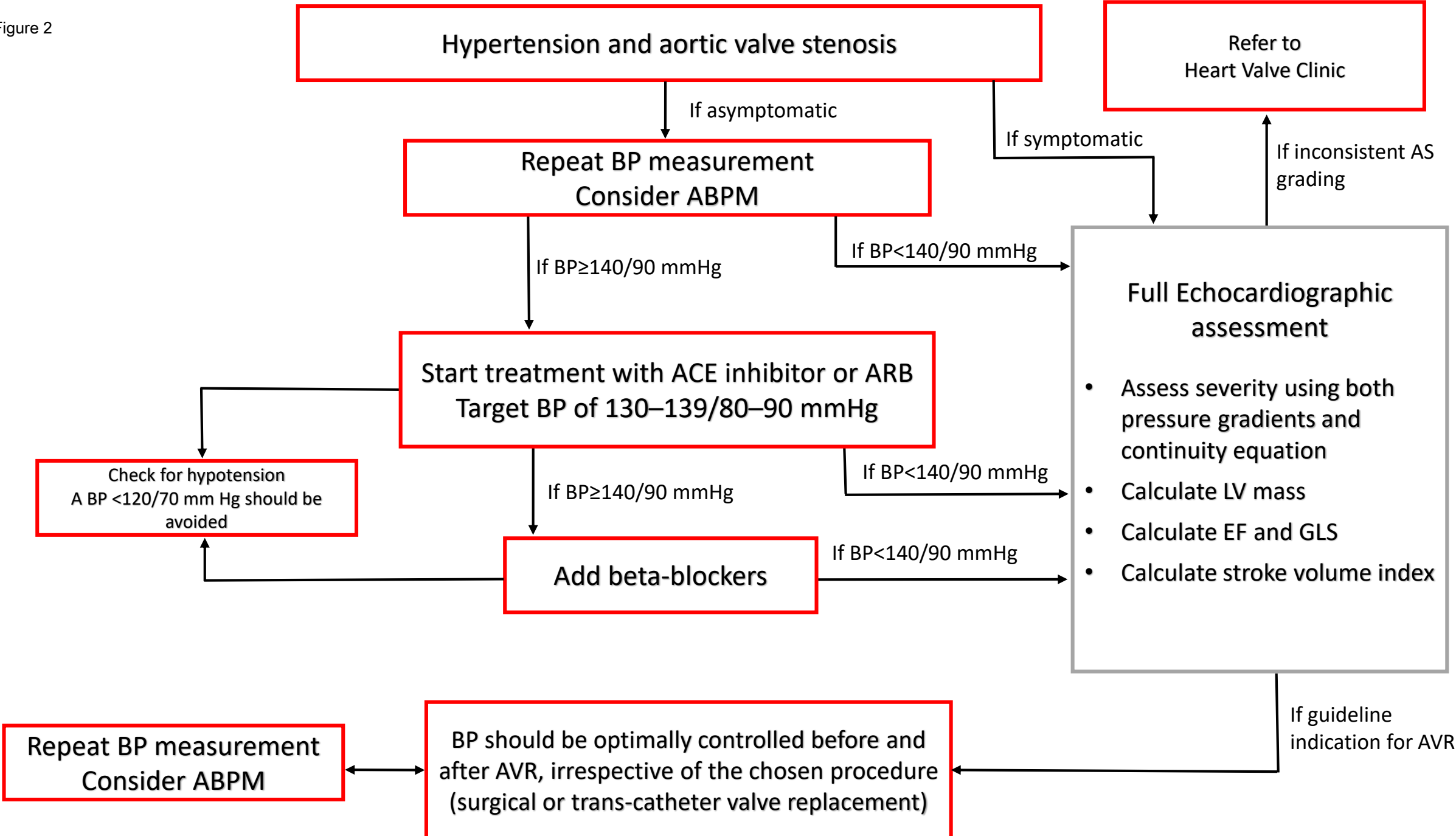

Legend: AS aortic stenosis, BP blood pressure, ABPM ambulatory blood pressure monitoring, ACE angiotensin converting enzyme, ARB Angiotensin receptor blocker, LV left ventricular, GLS global longitudinal strain, AVR aortic valve replacement